Blood Vessels

Arm and Leg Models



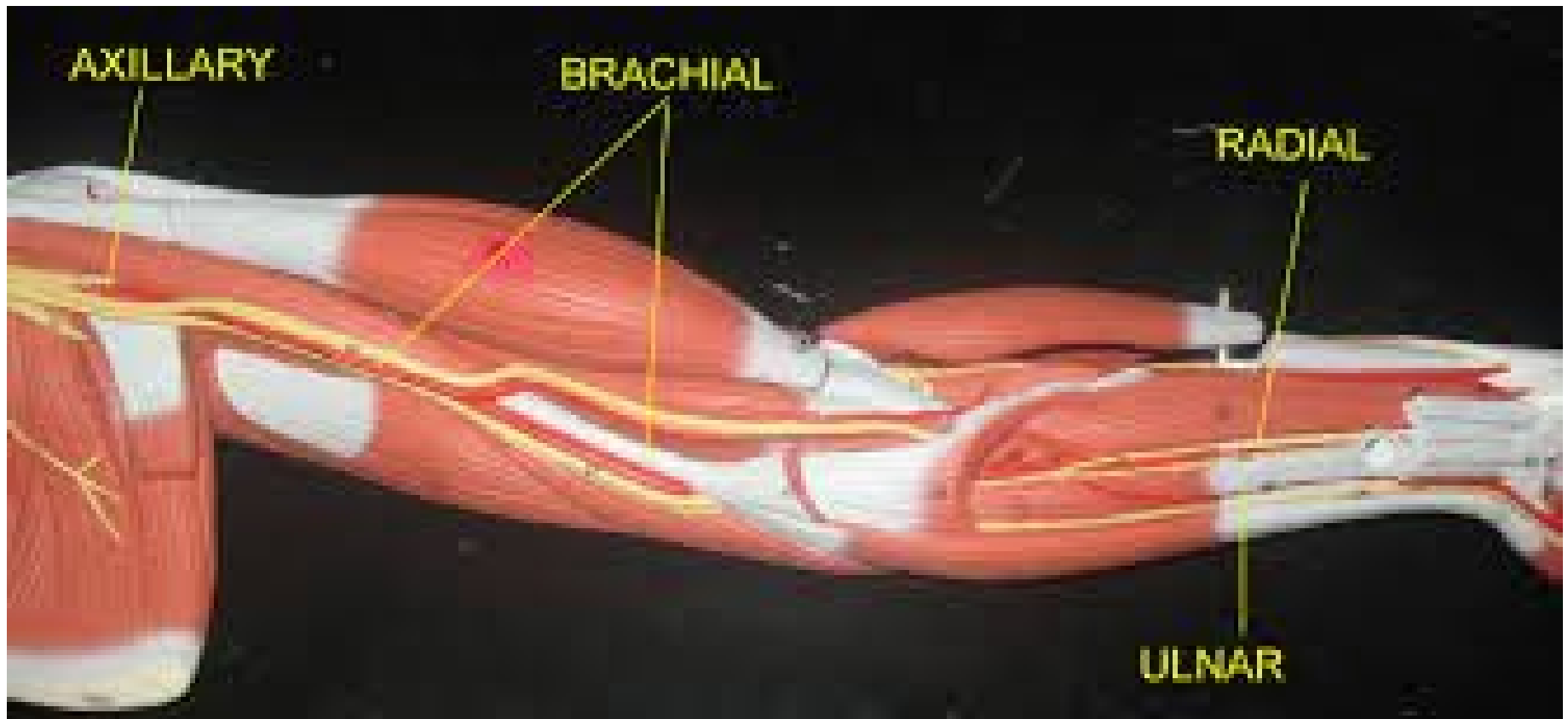

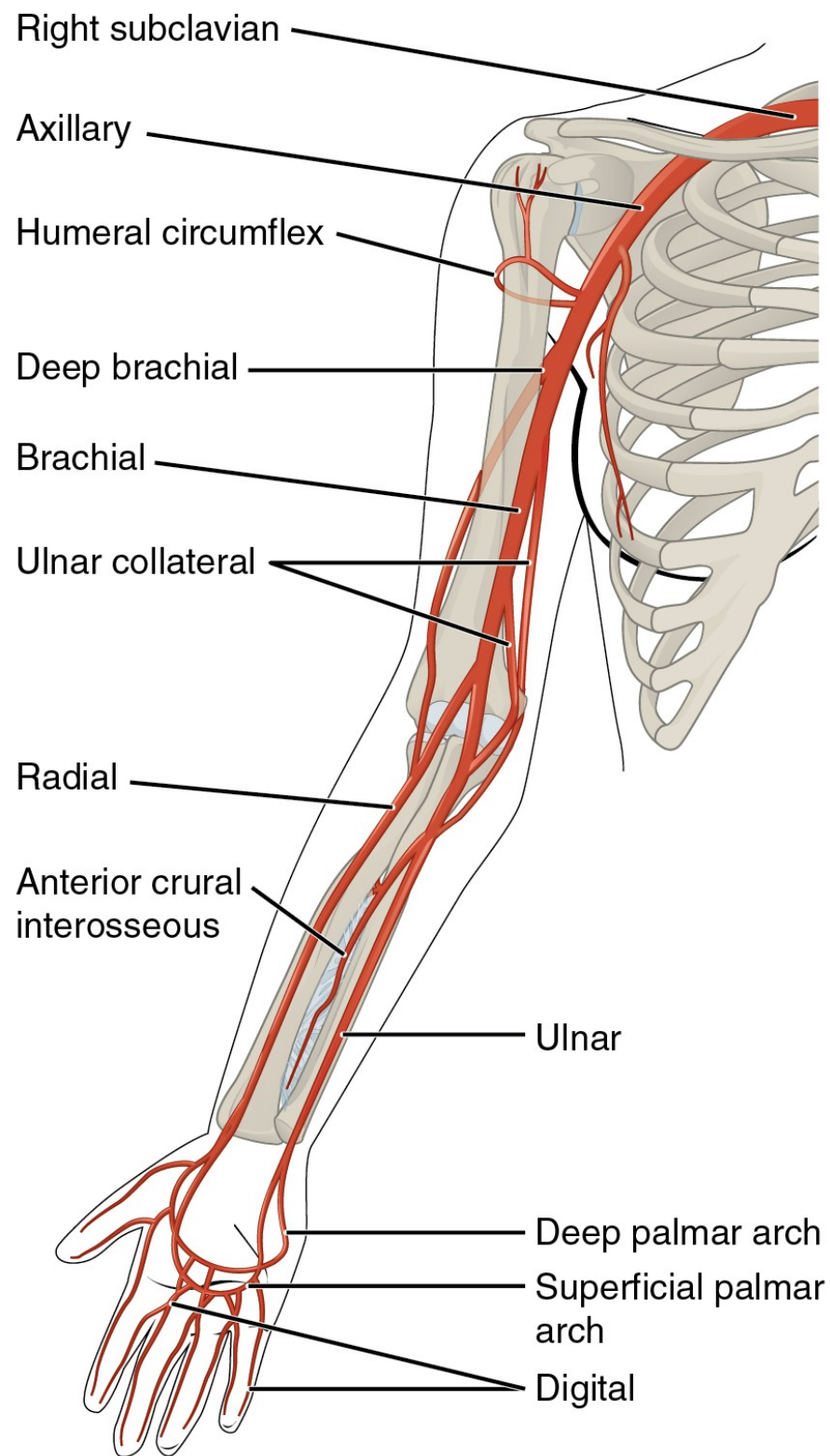

AXILLARY

BRACHIAL

RADIAL

ULNAR

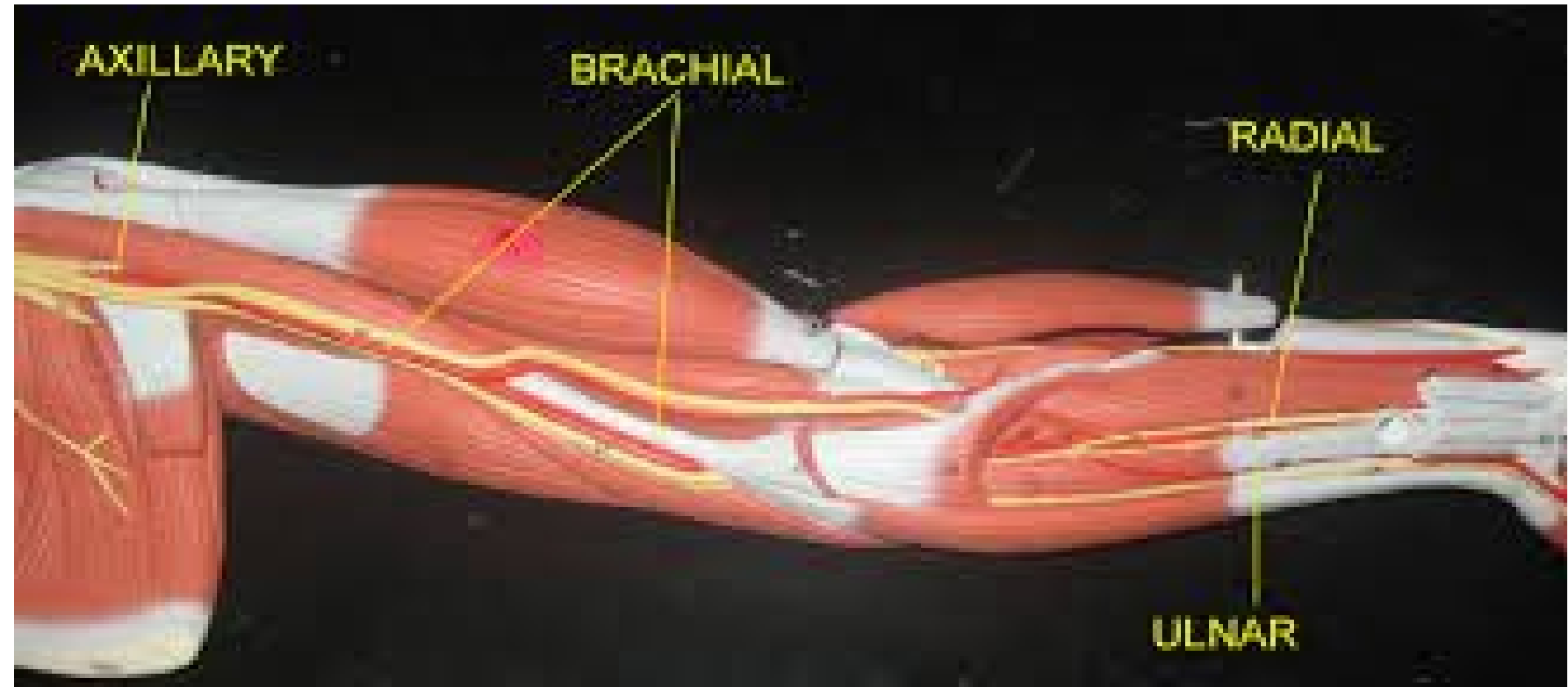

Superficial palmar arch

Ulnar artery

Radial artery

Brachial artery





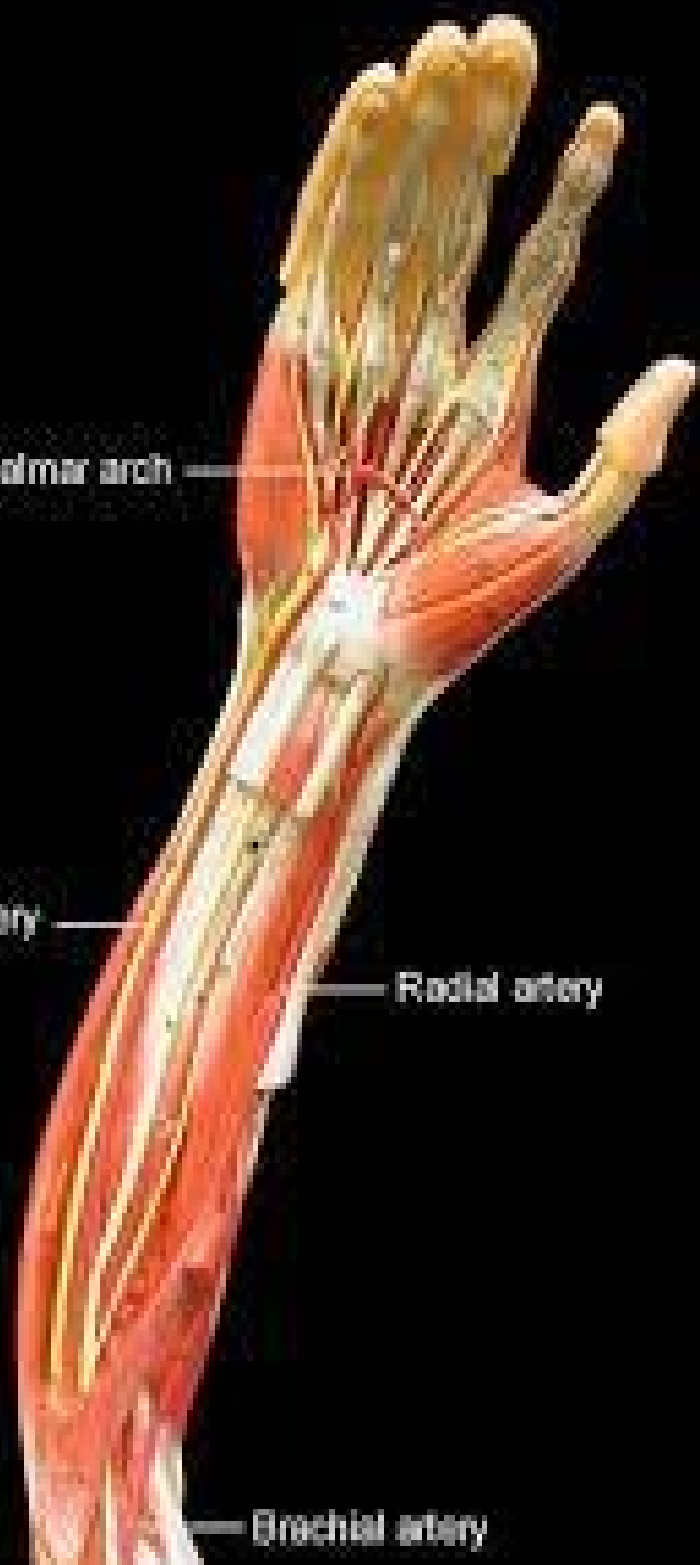

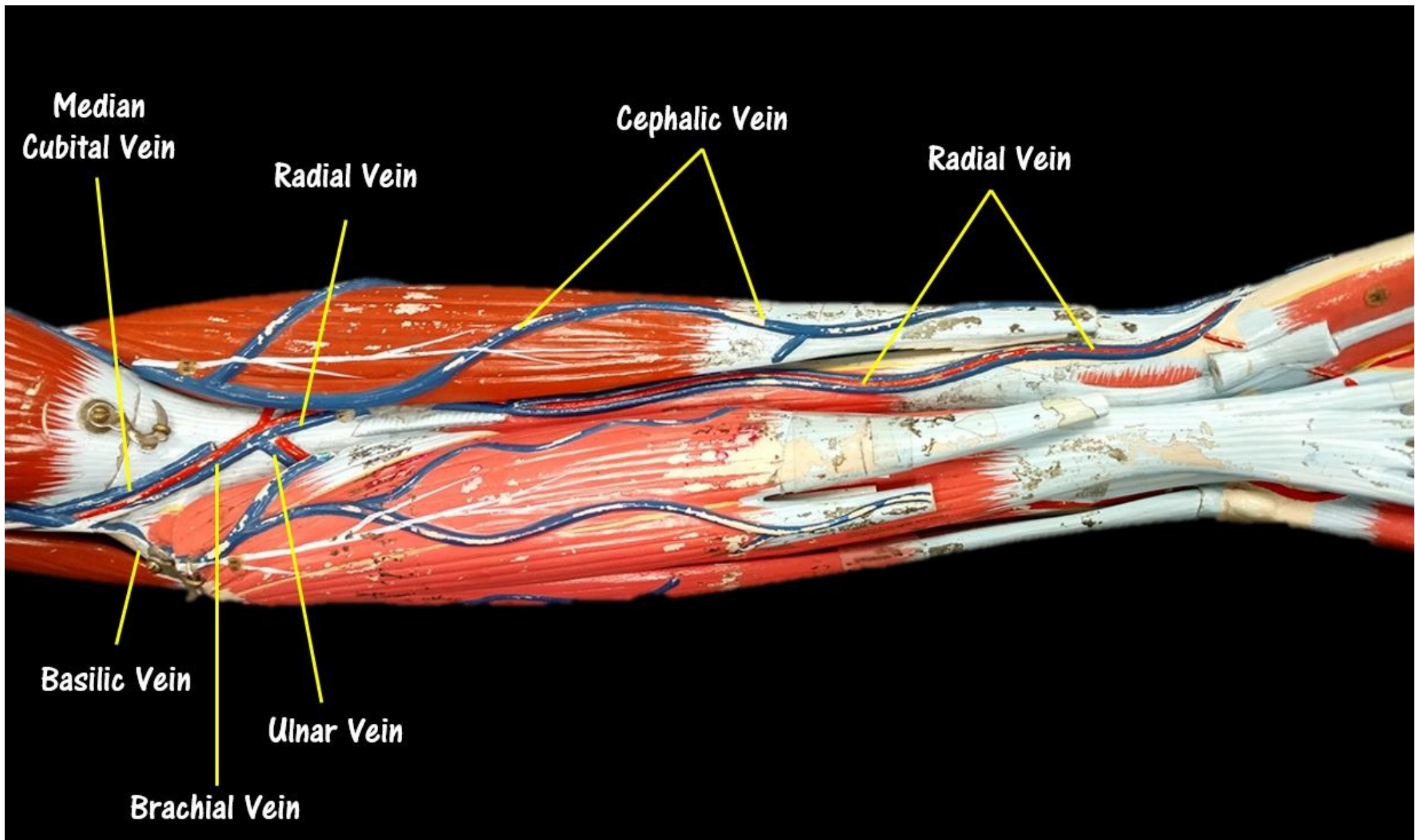

Right subclavian vein

Axillary vein

Brachial vein

Cephalic vein

Basilic vein

Median cubital vein

Median vein
of the forearm

Cephalic vein

Radial vein

Basilic vein

Ulnar vein

Deep palmar
venous arch

Superficial palmar
venous arch

Digital veins

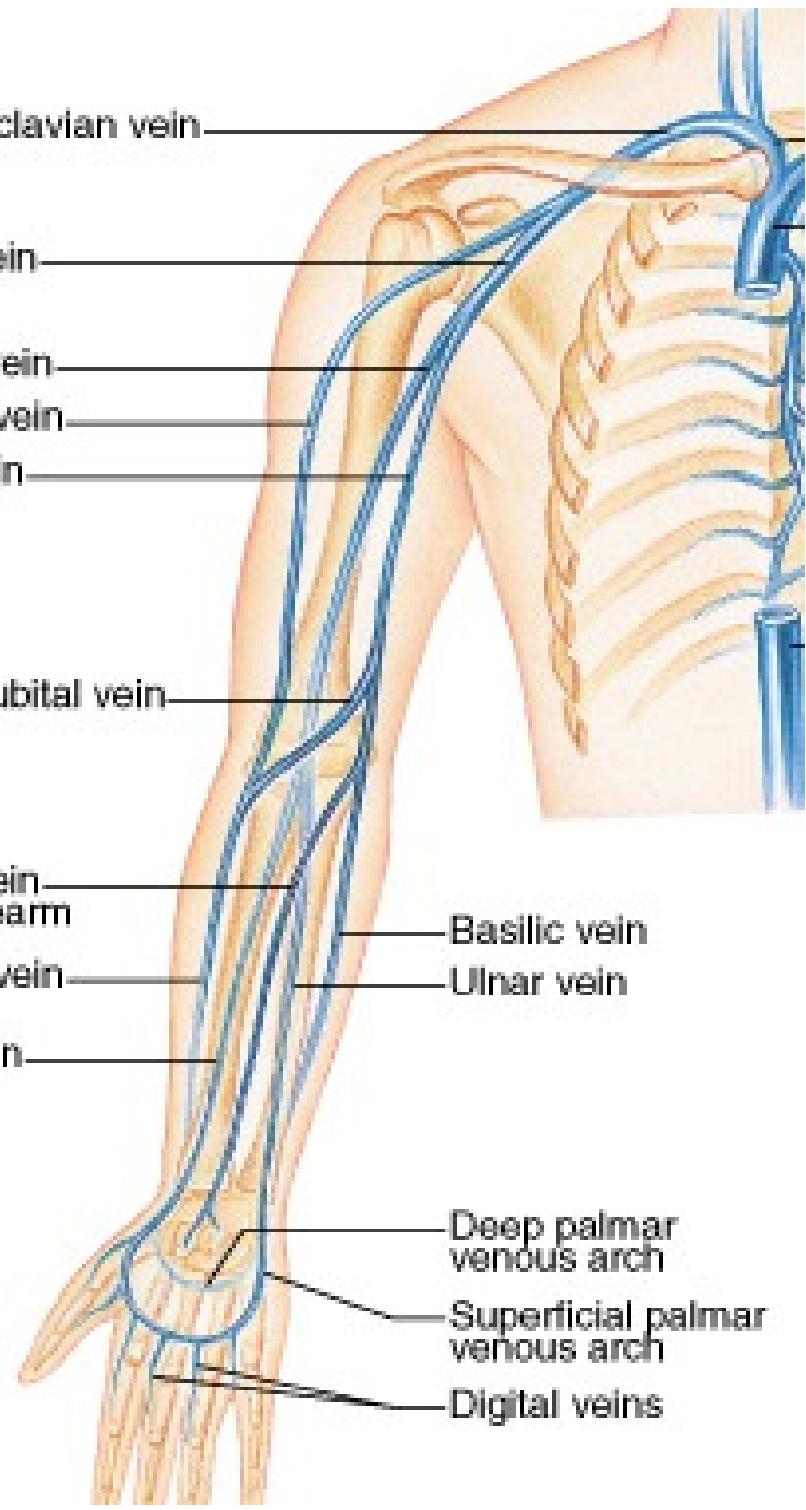

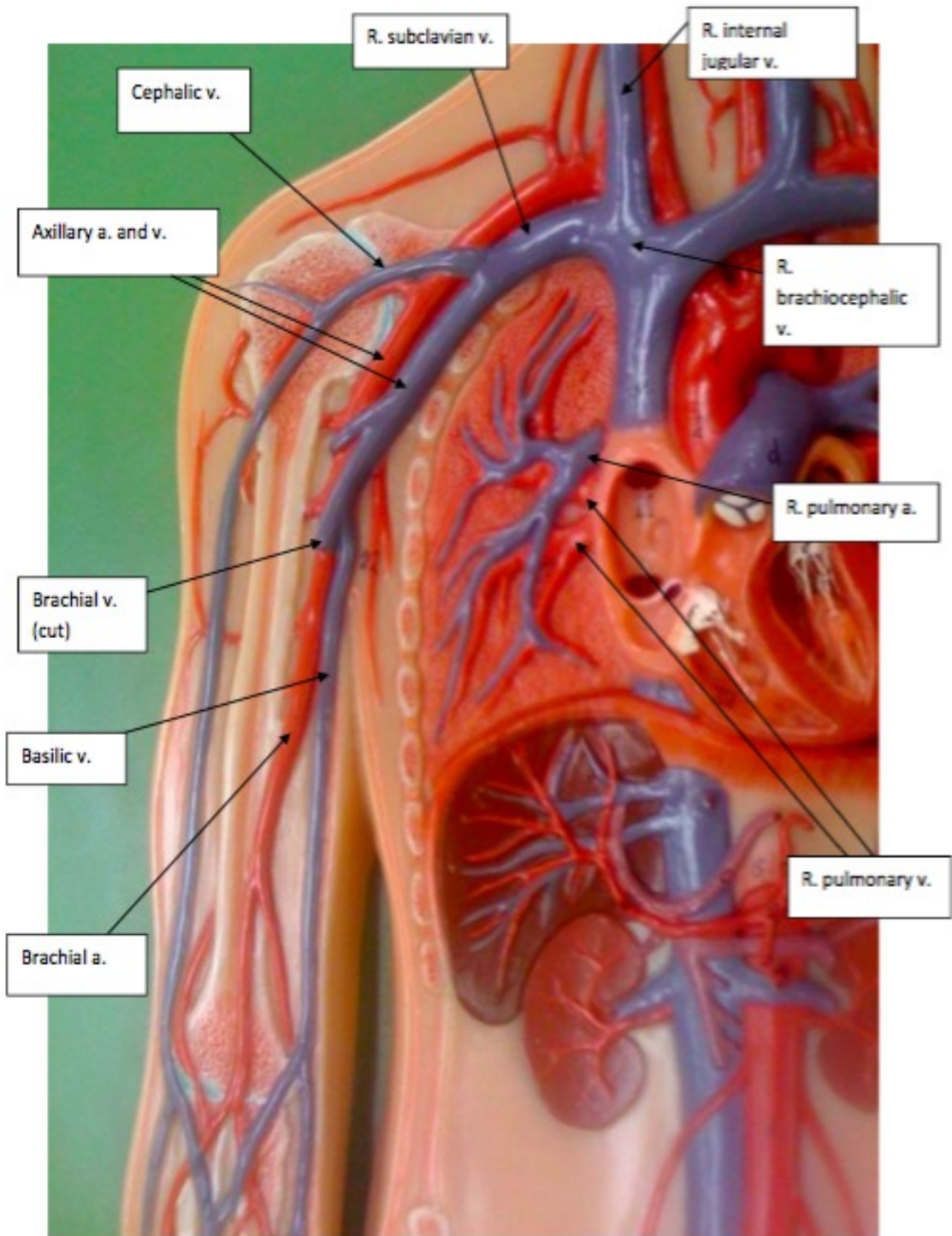

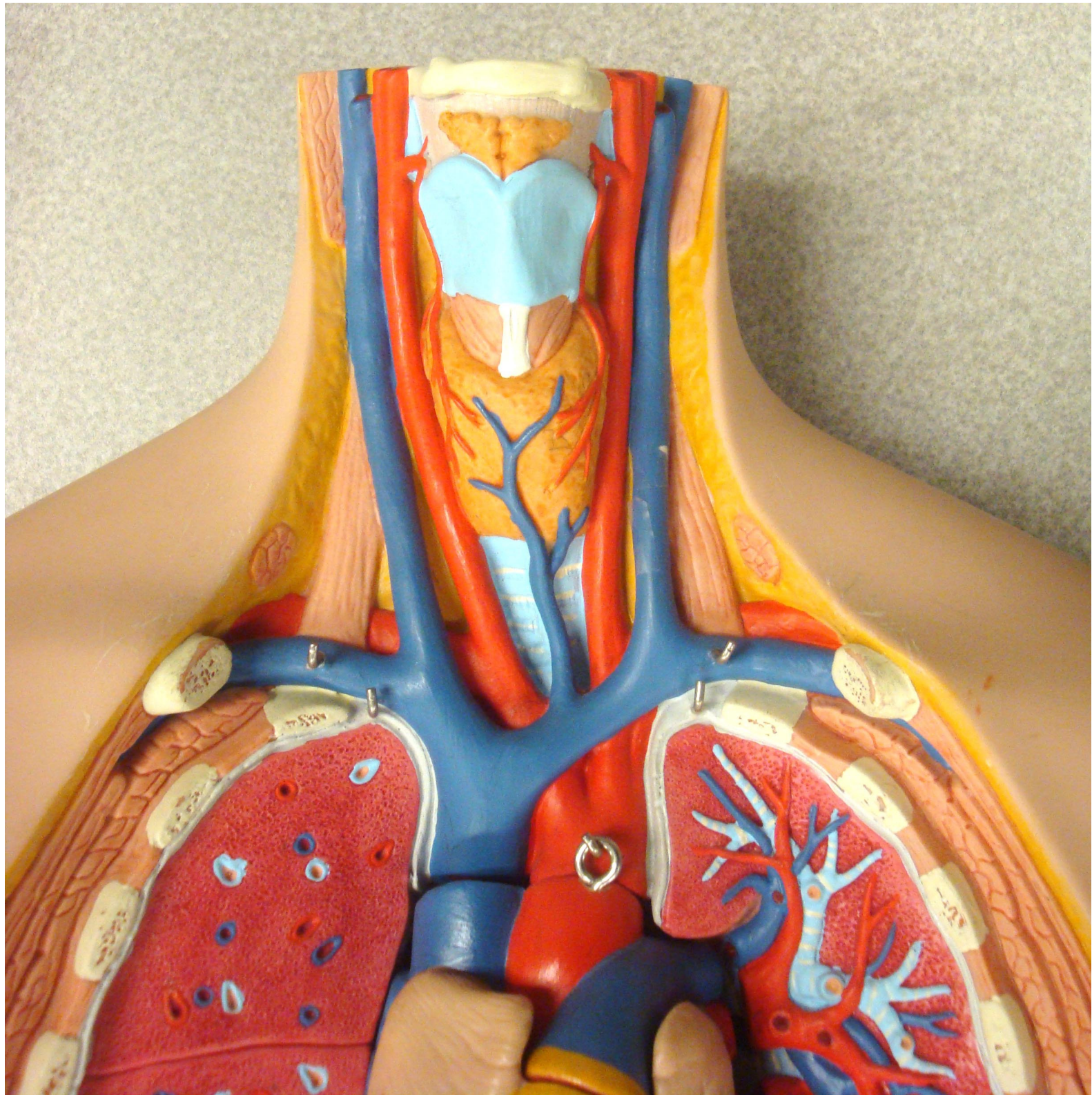

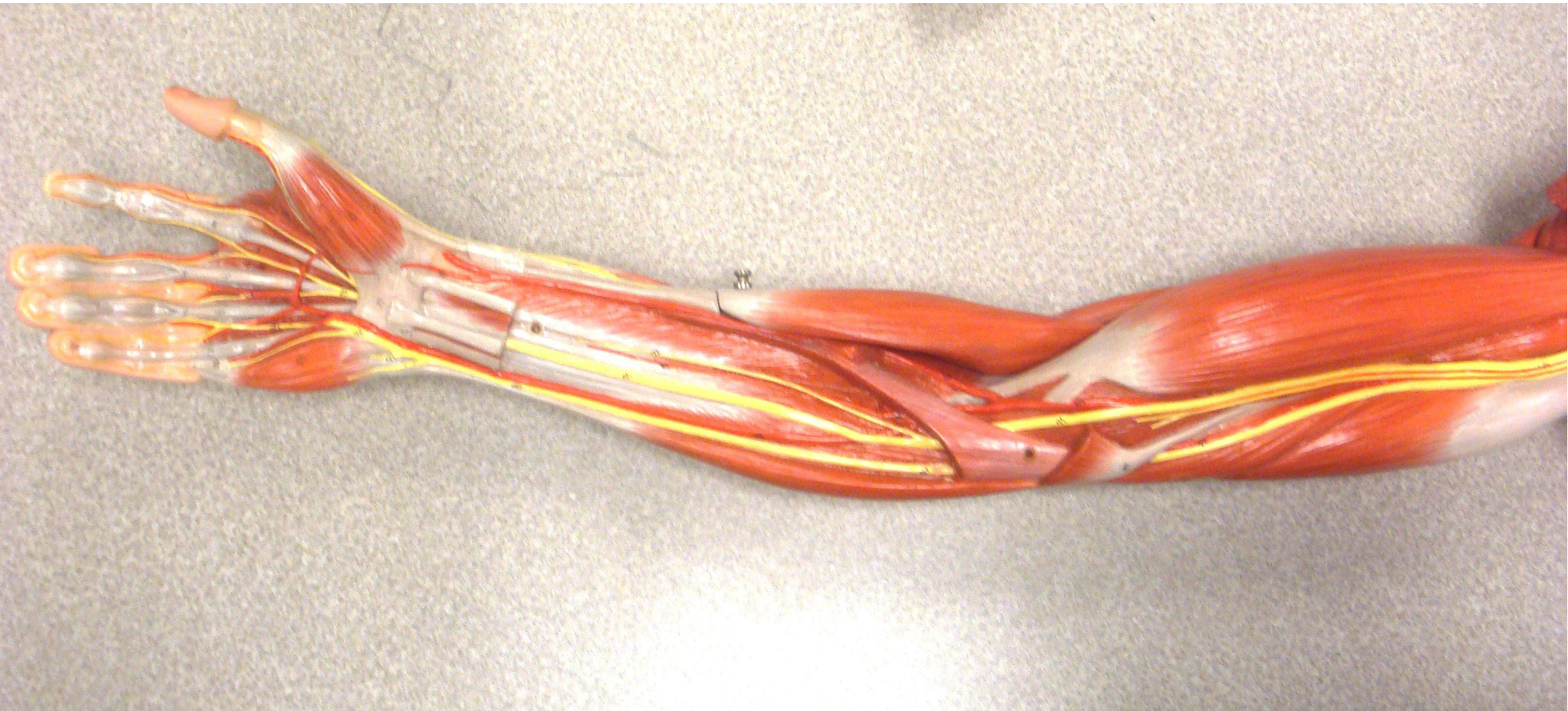

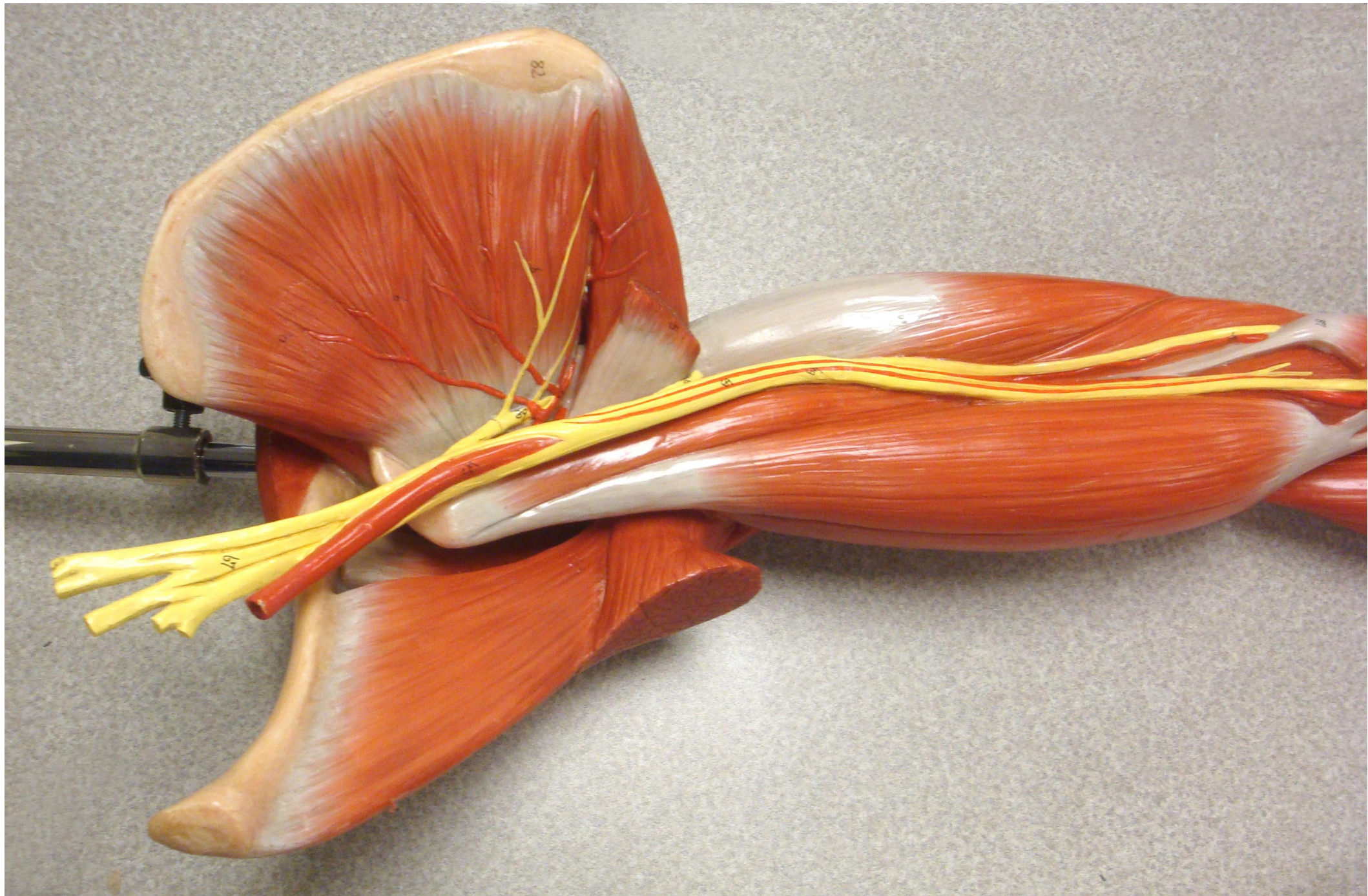

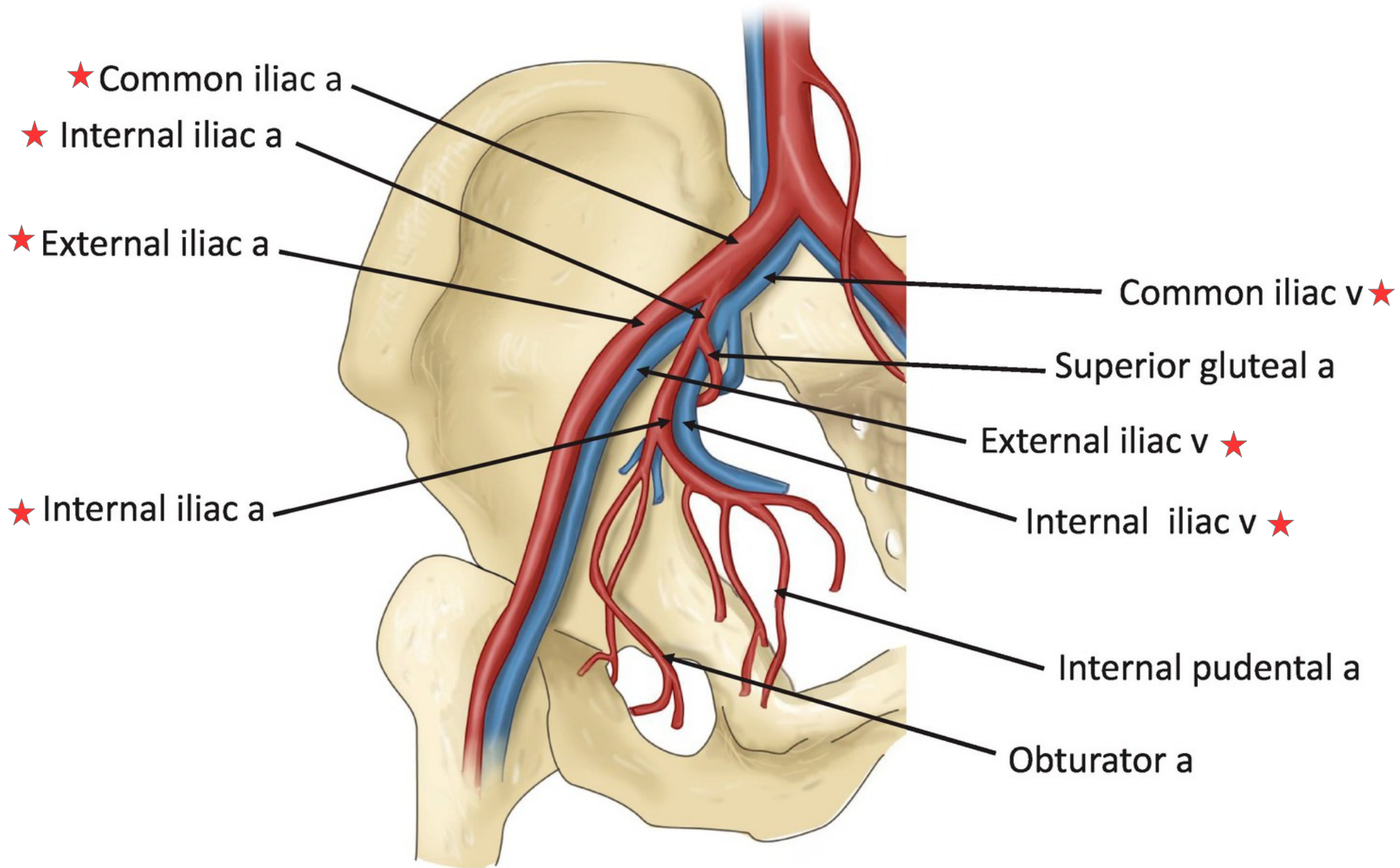

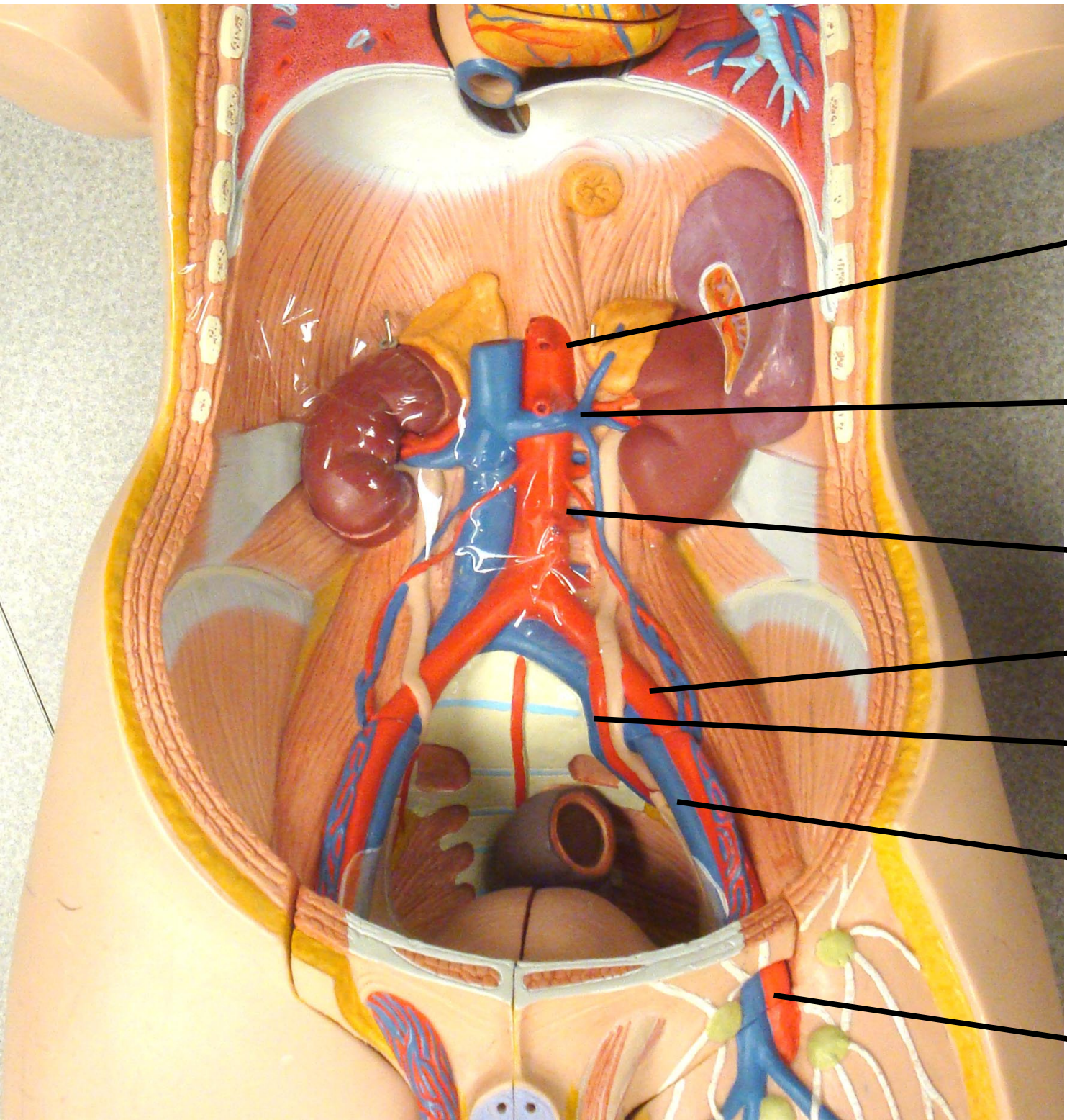

Superior vena cava

Inferior vena cava

Aorta

Pulmonary artery

Pulmonary vein

Inferior vena cava

Inferior vena cava

External iliac artery

Femoral artery

